CASO 2

Donna di 68 anni giunge in PS per dolori addominali e vomito:

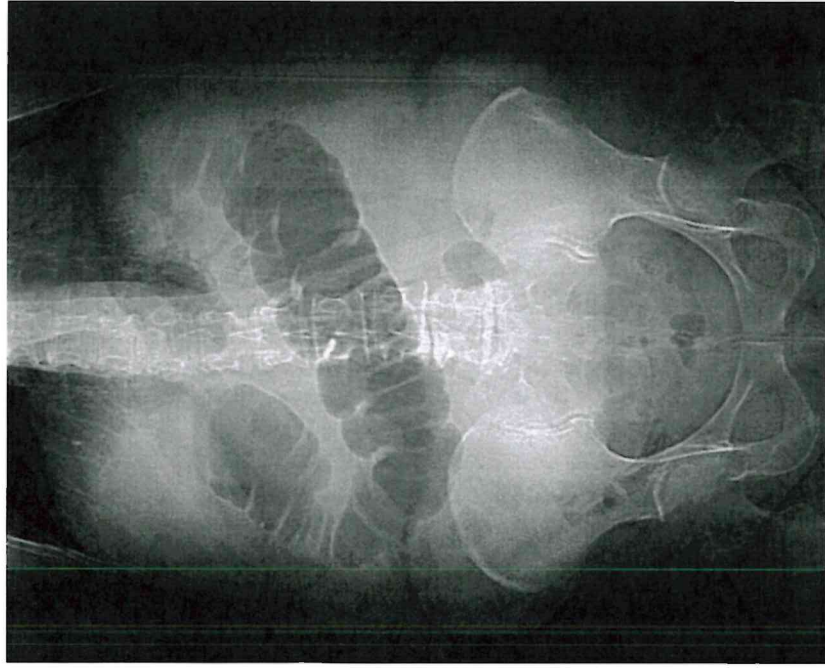

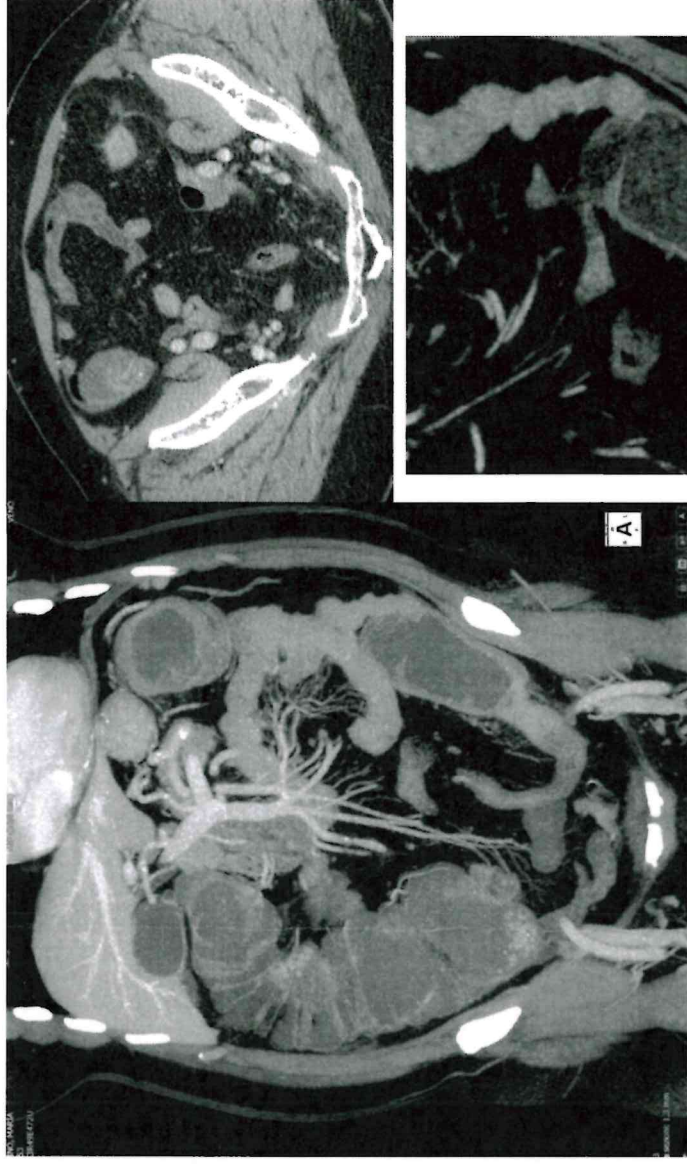

ESTRATTA
Leah B.

NON STRATTA
Lanc B.

Caso 3

Paziente 63 aa, dolore addominale acuto rapidamente ingravescente, melena



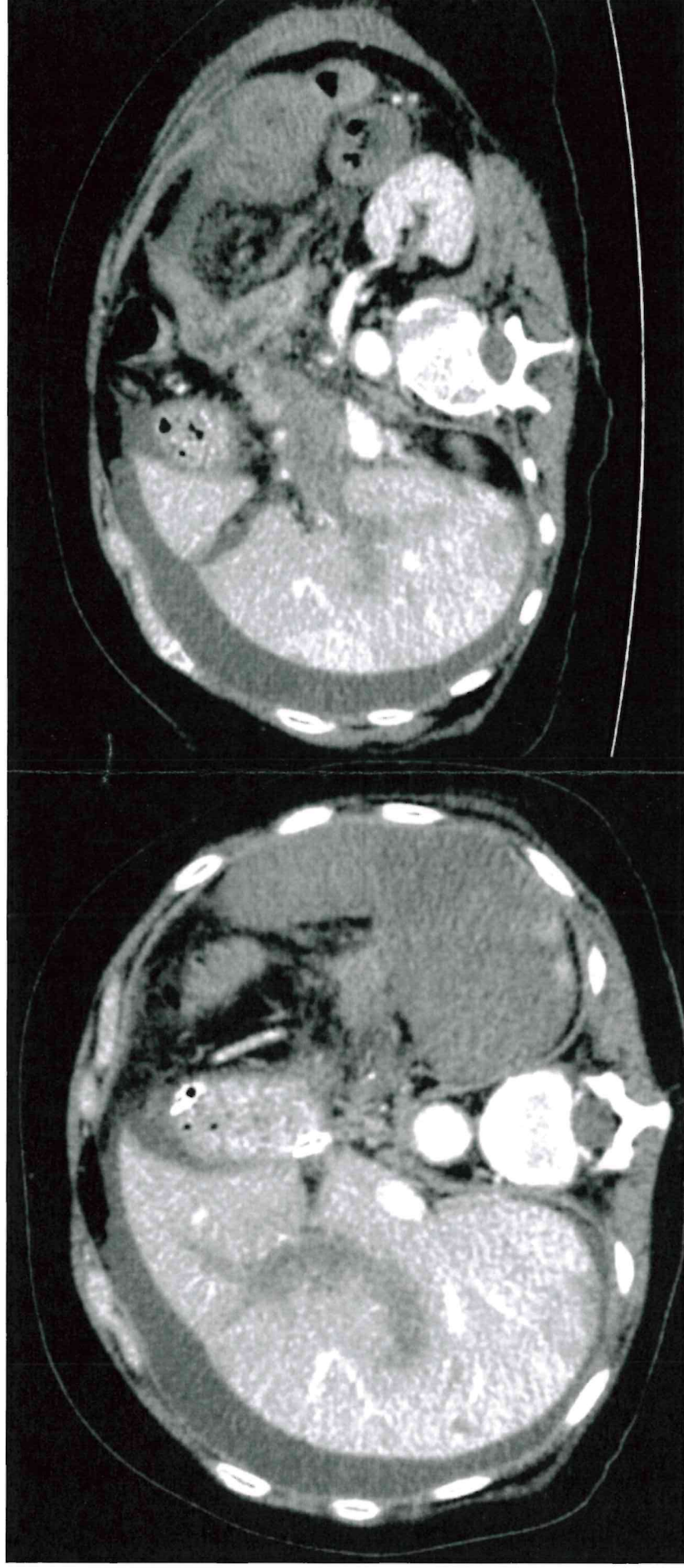

NON ESTRATTA

General B.

Caso 1

Paziente 68 aa

emiplegia dx e afasia globale insorte da 3 ore circa

NIHSS: 18

